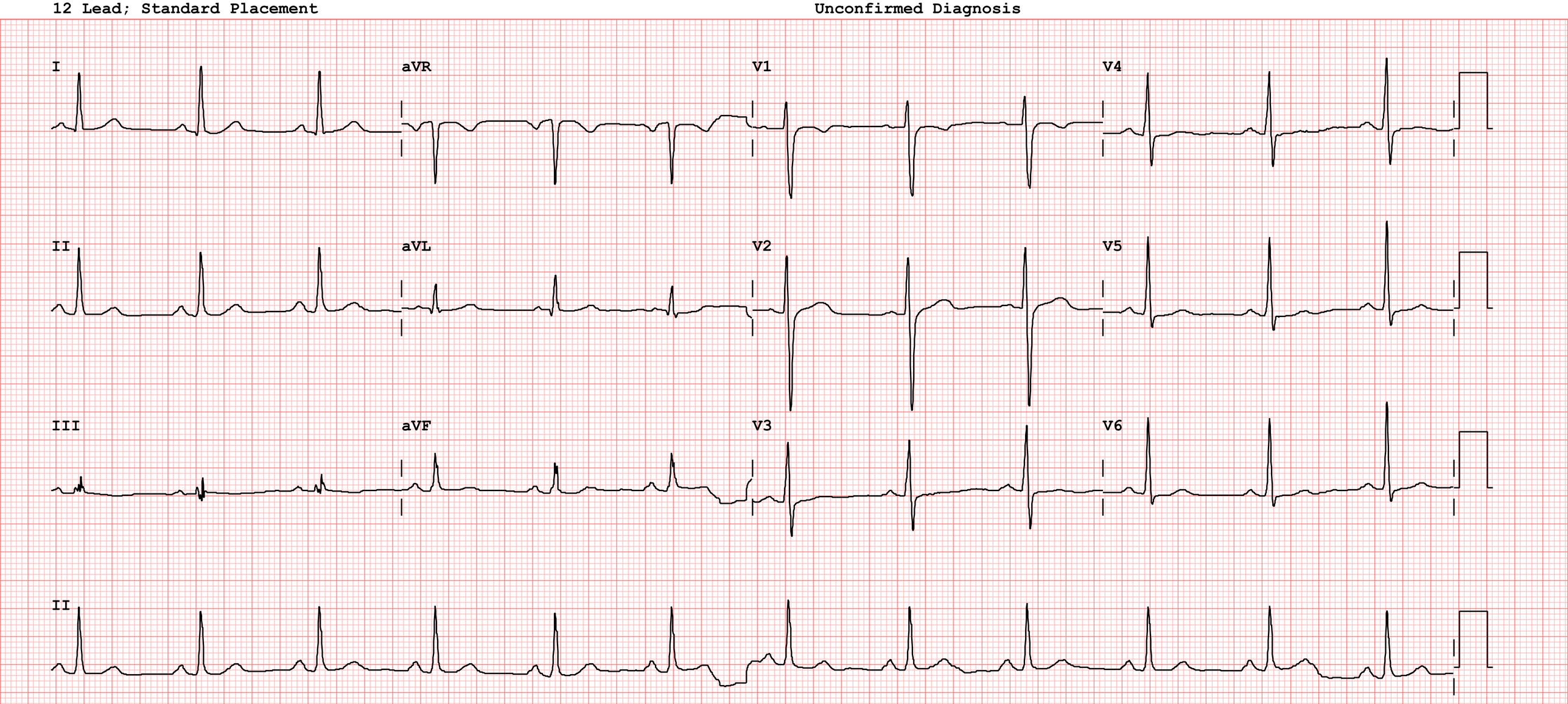
BOTLA RAMESH 26/08/2020 10:21:01

50 Years Male SRINIVASA HEART CENTRE,HNK,WGL.

Rate	71	. SINUS RHYTHM	normal P axis, V-rate 50- 99
RR	845	. CONSIDER LEFT ATRIAL ENLARGEMENT	wide or notched P waves
PR	166	. BORDERLINE T WAVE ABNORMALITIES	T/QRS ratio < 1/20 or flat T
QRSD	92		
QT	378		
QTcB	411		
QTcF	400		
--AXIS--			
P	50		
QRS	39		
T	20		

- BORDERLINE ECG -

12 Lead; Standard Placement Unconfirmed Diagnosis



Device: Speed: 25 mm/sec Limb: 10 mm/mV Chest: 10.0 mm/mV F 60~ 0.15-150 Hz 100B CL P?